

AD _____

Award Number: DAMD17-02-1-0190

TITLE: Mechanisms and Treatment of Progressive Damage After
Traumatic Brain Injury

PRINCIPAL INVESTIGATOR: Helen M. Bramlett, Ph.D.

CONTRACTING ORGANIZATION: University of Miami School of Medicine
Miami, Florida 33136

REPORT DATE: February 2003

TYPE OF REPORT: Annual

PREPARED FOR: U.S. Army Medical Research and Materiel Command
Fort Detrick, Maryland 21702-5012

DISTRIBUTION STATEMENT: Approved for Public Release;
Distribution Unlimited

The views, opinions and/or findings contained in this report are those of the author(s) and should not be construed as an official Department of the Army position, policy or decision unless so designated by other documentation.

20030509 063

REPORT DOCUMENTATION PAGE

Form Approved
OMB No. 074-0188

Public reporting burden for this collection of information is estimated to average 1 hour per response, including the time for reviewing instructions, searching existing data sources, gathering and maintaining the data needed, and completing and reviewing this collection of information. Send comments regarding this burden estimate or any other aspect of this collection of information, including suggestions for reducing this burden to Washington Headquarters Services, Directorate for Information Operations and Reports, 1215 Jefferson Davis Highway, Suite 1204, Arlington, VA 22202-4302, and to the Office of Management and Budget, Paperwork Reduction Project (0704-0188), Washington, DC 20503

1. AGENCY USE ONLY (Leave blank)		2. REPORT DATE February 2003	3. REPORT TYPE AND DATES COVERED Annual (1 Feb 02 - 31 Jan 03)	
4. TITLE AND SUBTITLE Mechanisms and Treatment of Progressive Damage After Traumatic Brain Injury			5. FUNDING NUMBERS DAMD17-02-1-0190	
6. AUTHOR(S) : Helen M. Bramlett, Ph.D.				
7. PERFORMING ORGANIZATION NAME(S) AND ADDRESS(ES) University of Miami School of Medicine Miami, Florida 33136 E-Mail: hbramlett@miami.edu			8. PERFORMING ORGANIZATION REPORT NUMBER	
9. SPONSORING / MONITORING AGENCY NAME(S) AND ADDRESS(ES) U.S. Army Medical Research and Materiel Command Fort Detrick, Maryland 21702-5012			10. SPONSORING / MONITORING AGENCY REPORT NUMBER	
11. SUPPLEMENTARY NOTES Original contains color plates: All DTIC reproductions will be in black and white.				
12a. DISTRIBUTION / AVAILABILITY STATEMENT Approved for Public Release; Distribution Unlimited				12b. DISTRIBUTION CODE
13. Abstract (Maximum 200 Words) (abstract should contain no proprietary or confidential information) The purpose of this contract is to characterize progressive atrophy associated with long-term behavioral changes after traumatic brain injury (TBI) in the rat. In addition, mechanisms that contribute to this progressive atrophy will be studied in order to determine what appropriate treatment strategies can be designed to target these mechanisms. These studies utilize an established model of TBI that mimics many pathological and behavioral components of human head injury. Due to the chronic outcome measurements of the studies proposed, they are still ongoing. Therefore, no findings from these experiments can be reported yet. However, the initial study on progressive atrophy after TBI has been published. This study demonstrated both gray and white matter atrophy in vulnerable structures following TBI.				
14. SUBJECT TERMS: traumatic brain injury, progressive atrophy, axonal damage, hypoperfusion, protein aggregation				15. NUMBER OF PAGES 13
				16. PRICE CODE
17. SECURITY CLASSIFICATION OF REPORT Unclassified	18. SECURITY CLASSIFICATION OF THIS PAGE Unclassified	19. SECURITY CLASSIFICATION OF ABSTRACT Unclassified	20. LIMITATION OF ABSTRACT Unlimited	

NSN 7540-01-280-5500

Standard Form 298 (Rev. 2-89)
Prescribed by ANSI Std. Z39-18
298-102

Table of Contents

Cover	1
SF298	2
Introduction.....	4
Body	4
Key Research Accomplishments.....	5
Reportable Outcomes.....	5
Conclusions.....	5
References.....	5
Appendices.....	5

INTRODUCTION:

Traumatic brain injury (TBI) can result in long-term disability for the human head injured population. The costs to both civilian and military components of society can be astronomical and is currently estimated at 48.3 billion dollars per year. Therefore, it is important to understand the progressive nature of TBI in order to provide avenues for potential therapeutic intervention to attenuate long-term deficits. The purpose of this grant is to study the role of progressive atrophy after TBI in terms of chronic neurobehavioral deficits and proposed contributing injury mechanisms. In addition, novel therapeutic strategies targeted at these injury mechanisms will be tested in order to attenuate the long-term behavioral deficits. Proposed studies will make use of an established model of TBI, behavioral outcome measures and quantitative histopathology.

BODY:

Year 1 of this grant's approved statement of work is as follows: "In Year 1 we will begin to examine the regional and temporal profile of both gray and white matter damage after TBI. Animals will be tested for behavioral deficits in order to provide correlative data to compare to the histopathological findings. We will begin to study cellular vulnerability patterns after TBI using not only ultrastructural analysis of white and gray matter pathology but also immunocytochemistry." The experiments in Specific Aim 1 of this grant which encompass the regional and temporal profile of progressive atrophy after TBI and the sequelae of neurobehavioral deficits are well underway. I was able to hire a researcher to test the animals in August 2002, so it took a while to get the experiment started. To date we have produced and are testing the following number of animals in each group for these studies:

Exp. 1A & 1B	Time Points				
Groups	14 days	1 month	4 months	8 months	12 months
TBI-mild	5	4	3	0	2
TBI-mod	5	2	3	3	3
TBI-severe	6	2	2	4	3
Sham	5	4	3	3	2

As you can appreciate from the table, to ensure that our behavioral parameters were correct we initiated the production of animals at the 14 day time point. We have since begun producing animals at the later time points because they will not be tested until next year. Some of the animals at the early time point have already completed behavioral testing and have been perfused and processed for volumetric histopathological evaluation and immunocytochemistry utilizing markers for white matter damage. Animals are being produced on a weekly basis so we anticipate completing these studies on time. Our initial study supported by this contract for the characterization of progressive atrophy following TBI was published (Bramlett et al., 2002) and has been included in the appendix.

We have also begun to determine ultrastructural changes in both white and gray matter with thick plastic embedding. A post-doc was hired in July 2002 to work on this experiment. There is somewhat of a learning curve in performing the TBI surgery, but the post-doc has now mastered it. Animals are being produced and preliminary analyses on specifically vulnerable

structures for this experiment has been completed. Thick-plastic sectioning is a time-consuming process and only those structures most vulnerable after TBI will be utilized for this study.

KEY RESEARCH ACCOMPLISHMENTS:

1. All experiments pertaining to the State of Work for Year 1 have been begun and are well underway.
2. Appropriate personnel have been hired to complete these experiments.

REPORTABLE OUTCOMES:

Bramlett HM, Dietrich WD. (2002) Characterization of gray and white matter structural changes one year after traumatic brain injury in the rat. *Acta Neuropathol* 103:607-614.

The principal investigator, Helen M. Bramlett, reported on findings from the above mentioned manuscript during a presentation at Nihon University, Tokyo, Japan, June 2002.

CONCLUSIONS:

The histopathological and behavioral data are in the process of being analyzed. Because the experimental groups are randomized, the code has not been broken yet for the behavior. However, a preliminary analysis of the data at the half-way point will be performed during the next reporting period. We anticipate being able to demonstrate behavioral correlates with the progressive atrophy which will provide evidence for the feasibility of targeting long-term outcome for treatment. At this time no changes in the experimental design are anticipated for the studies in the Year 1 Statement of Work.

REFERENCES:

Bramlett HM, Dietrich WD. (2002) Characterization of gray and white matter structural changes one year after traumatic brain injury in the rat. *Acta Neuropathol* 103:607-614.

APPENDICES:

See attached original manuscript.

Helen M. Bramlett · W. Dalton Dietrich

Quantitative structural changes in white and gray matter 1 year following traumatic brain injury in rats

Received: 30 July 2001 / Revised: 14 November 2001 / Accepted: 21 November 2001 / Published online: 20 March 2002
© Springer-Verlag 2002

Abstract There is evidence for chronic atrophy after human head trauma, which may be associated with long-term functional deficits. However, using established models of traumatic brain injury (TBI) only limited data are available for clarifying the extent of progressive gray and white matter atrophy. In the present study, male Sprague-Dawley rats underwent moderate (2.01–2.21 atm) parasagittal fluid percussion brain injury ($n=7$) or sham ($n=3$) surgery and were killed at 1 year post TBI. Semiserial sections were obtained through the neuraxis and double stained with hematoxylin and eosin to demarcate gray matter structures and Luxol fast blue for white matter visualization. Both ipsilateral and contralateral volume measurements were obtained for the following structures: cerebral cortex, hippocampus, dentate gyrus, thalamus, lateral ventricle, external capsule, internal capsule, cerebral peduncle and corpus callosum. Quantitative assessment of ipsilateral gray matter structures from TBI rats revealed significant reductions in cerebral cortical area measurements posterior from the trauma epicenter compared to sham animals. Importantly, several white matter tracts exhibited dramatic atrophy. A comparison of TBI and sham groups demonstrated a significant ($P<0.05$) decrease in the external capsule and cerebral peduncle volumes ($P<0.007$). In addition, there was a significant volume expansion (533% of control) of the ipsilateral lateral ventricle ($P<0.03$). These novel data emphasize the need to clarify the pathophysiology of progressive white matter damage after TBI and the development of therapeutic strategies to target white matter pathology.

Keywords Atrophy · Fluid percussion injury · Histopathology · Chronic · Rat

Introduction

Human head trauma frequently results in chronic disability [18, 30, 31, 45, 54, 55] associated with long-lasting cognitive [18, 30, 31, 46, 54, 55] and motor [31, 54] problems. Persistence of functional deficits results in a poor prognosis for the head-injured patient population. To provide adequate treatment strategies for these behavioral abnormalities, an understanding of acute as well as progressive neuropathological changes after traumatic brain injury (TBI) must be clarified. Whether progressive damage is due to long-lasting consequences of the primary insult (i.e., Wallerian degeneration) [1, 24, 43, 49], or results from progressive secondary injury mechanisms remains to be determined [6, 10, 11, 20, 42].

Several clinical [3, 4, 12, 22, 49, 56] and experimental [5, 20, 47, 51] studies have reported evidence for progressive atrophic changes after TBI. After human TBI, Anderson and Bigler [3] reported widespread atrophy of both white and gray matter structures. In that study, the extent of ventricular expansion was positively correlated with more severe neuropsychological impairments in memory. Anderson and Bigler [2] further reported that trauma-induced dilation of the anterior horn of the lateral ventricle was associated with atrophy of the corpus callosum in patients. Interestingly, ventricular dilation was not associated with shrinkage of the caudate nucleus and, therefore, these investigators proposed that ventricular dilation was not primarily due to gray matter loss. Other investigators have demonstrated relationships between cognitive outcome and degrees of atrophy after injury [12, 45].

Atrophic changes in gray and white matter may underlie some of the chronic functional deficits observed in TBI patients following neuropsychological testing. This hypothesis is supported by clinical data reporting an association between head trauma and the late occurrence of several neurodegenerative diseases including Alzheimer's disease [33, 36]. However, only recently have experimental studies been concerned with more chronic histopathological and behavioral consequences of TBI. Bramlett et

H.M. Bramlett (✉) · W.D. Dietrich
Department of Neurological Surgery, Neurotrauma Research Center,
and The Miami Project To Cure Paralysis,
University of Miami School of Medicine,
P.O. Box 016960, Mail R-48, Miami, FL 33101, USA
e-mail: hbramlett@miami.edu,
Tel.: +1-305-243-8926, Fax: +1-305-243-3914

al. [5] reported a decrease in volume of several ipsilateral gray matter structures, relative to the contralateral hemisphere and sham operated animals, at 2 months following moderate parasagittal fluid percussion (FP) brain injury. In that study, the ipsilateral structures that were affected included the cerebral cortex, thalamus, hippocampus and dentate gyrus with an enlargement of the lateral ventricle. This work was extended by Smith et al. [47], who reported progressive tissue loss within the cortex and hippocampus at various times up to 1 year following lateral FP injury. Both studies [5, 47] reported expansion of the lateral ventricle, a phenomenon which is also observed in TBI patients [3]. Additionally, Dixon et al. [20] recently reported similar findings in a model of controlled cortical impact trauma (CCI). Comparison of tissue obtained at 3 weeks and 1 year post-injury demonstrated a significant hemispheric volume loss, and again expansion of the ipsilateral lateral ventricle.

It is important to emphasize that previous experimental studies primarily restricted their analysis to gray matter structures. This point is important because clinical studies have reported white matter atrophy [2, 3, 22, 49]. In TBI patients who present with deficits in higher cortical function, structural abnormalities in white matter tracts may underlie the lack of long-term functional improvement. The present study was therefore designed not only to assess gray matter atrophy in a clinically relevant model of TBI, but the existence of white matter atrophy. Using stains that target both gray and white matter, we report gray matter atrophy and for the first time white matter atrophic changes after moderate parasagittal FP injury at 1 year.

Materials and methods

Surgical procedures

Ten young adult male Sprague-Dawley rats were used for this experiment. Animals were maintained on a 12/12 (light/dark) cycle and given food ad libitum. All animal procedures followed the National Institutes of Health 'Guide for the Care and Use of Laboratory Animals' and were approved by the university's animal care and use committee. Animals were anesthetized 24 h prior to injury with equithesin (1.0 ml) and surgically prepared for parasagittal fluid percussion (FP) injury to the right hemisphere as described previously [15]. Briefly, a craniotomy (4.8 mm) was performed at 3.8 mm posterior to bregma and 2.5 mm lateral to the midline [40]. A plastic injury tube was placed over the exposed dura and bonded by adhesive. Dental acrylic was used to affix the injury tube to the skull. The scalp was then sutured closed and the animal was allowed to recover before being returned to the home cage.

After fasting overnight, a FP device was used to produce experimental TBI via the injury tube [19]. Intubated anesthetized rats (70% nitrous oxide, 0.5% halothane, and 30% oxygen) were subjected to a pressure pulse of moderate (2.01–2.21 atm) intensity (TBI, $n=7$). Prior to TBI, catheters were placed in the right femoral artery to monitor arterial blood pressure and blood gases. Rectal temperature and brain temperature were maintained at normothermic (37°C) levels prior to and 30 min after TBI. Sham animals underwent all surgical procedures except for the actual injury (Sham, $n=3$). Following these procedures, rats were placed in a standard housing environment consisting of a 17 inch×8.5 inch×8 inch plastic cage.

A



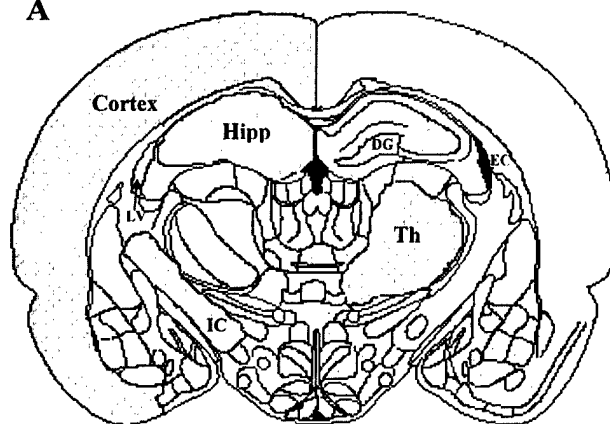

B

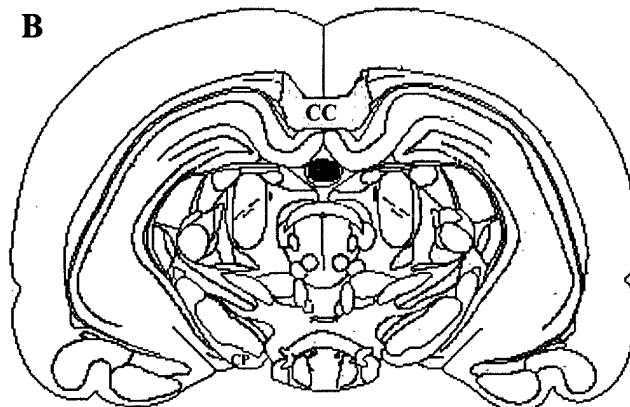

Fig. 1A, B Illustration of representative bregma levels from which structures were drawn [40]. **A** Level 3.3 posterior from bregma outlining cerebral cortex, hippocampus (Hipp), dentate gyrus (DG), lateral ventricle (LV), internal capsule (IC), thalamus (Th) and external capsule (EC). **B** Level 4.8 posterior from bregma outlining corpus callosum (CC) and cerebral peduncle (CP). Figures adapted from Paxinos and Watson [40]

Histopathology

Animals were killed 1 year after TBI or sham surgery. Animals were anesthetized and perfused transcardially with isotonic saline at a pressure of 100–120 mm Hg for 15 s. This was followed by fixative for 20 min (FAM, a mixture of 40% formaldehyde, glacial acetic acid and methanol; 1:1:8 by volume). After perfusion, the heads were immersed in FAM at 4°C for 24 h. The brains were then blocked and embedded in paraffin. Tissue sections (10 µm thick) were taken at 500-µm intervals throughout the neuraxis. Sections were then double stained with Luxol-fast blue and hematoxylin and eosin for histopathological assessment.

Coronal sections at multiple levels (0.8, 1.8, 3.3, 4.3, 5.8, 6.8, 7.3 mm posterior to bregma) were used for volumetric measurement [61]. Volume measurements for each structure were computed using area components from multiple semiserial sections using numeric integration of successive areas. Areas were determined by tracing the boundaries of each structure at a power of 1× from a minimum of three coronal sections at different bregma levels depending on the size of the structure using a camera lucida microscope attachment. Areas were calculated by retracing these drawings onto a digitizing tablet that was interfaced with a computer. The following ipsilateral and contralateral structures were analyzed: cerebral cortex, dentate gyrus, hippocampus, thalamus, lateral ventricle, external capsule, internal capsule, cerebral peduncle and corpus callosum. Figure 1 depicts the structures at representative bregma levels that were included in the analysis.

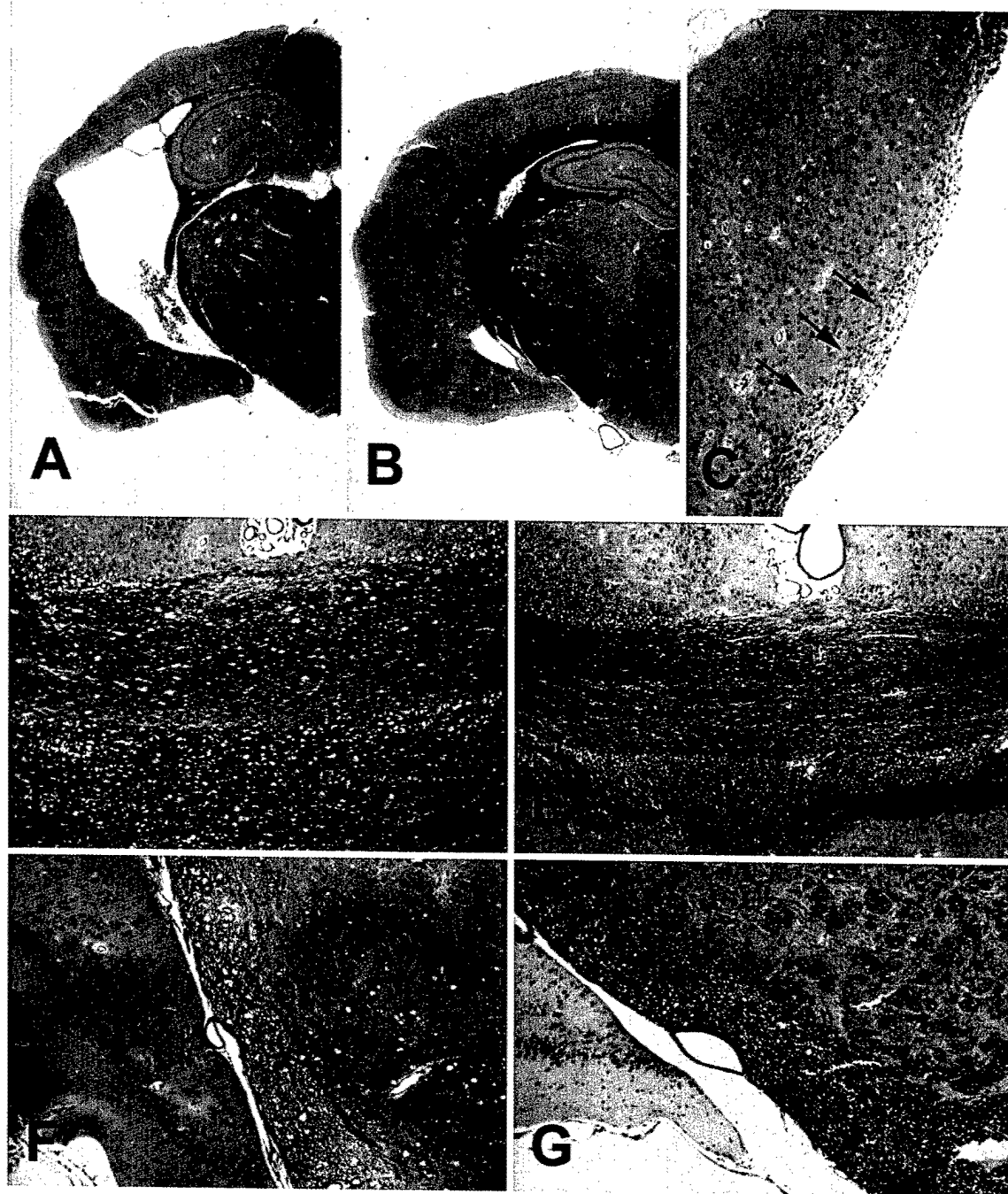

Fig. 2A–G Double-stained H&E and Luxol-fast blue sections 1 year after TBI or sham procedure. **A** TBI animal showing gross atrophy with marked expansion of the ipsilateral lateral ventricle. **B** Sham-operated animal appearing unremarkable. **C** Higher magnification of external capsule thinning (*arrows*) after TBI. **D** Loss of white matter staining in the corpus callosum following injury, possibly indicating demyelination (§). **E** Sham animal showing normally stained white matter fibers. **F** TBI animal demonstrating atrophic changes within ipsilateral cerebral peduncle. In contrast, sham animal shows unremarkable cerebral peduncle (**G**) (*TBI* traumatic brain injury). **A, B** $\times 25$; **C–E** $\times 220$; **F, G** $\times 96$

Statistical analysis

Histopathological data were expressed as mean \pm standard error (\pm SEM). Repeated measures analysis of the cerebral cortex areas

was performed across bregma levels posterior from the epicenter followed by Tukeys test. Ipsilateral and contralateral volume measurement comparisons between groups were analyzed using one-way ANOVA, $P < 0.05$ for significance.

Results

Histopathology

At 1 year following FP brain injury extensive atrophy of the ipsilateral hemisphere and expansion of the lateral ventricle was clearly evident (Fig. 2A). In contrast, sham animals at 1 year demonstrated a normal symmetrical ap-

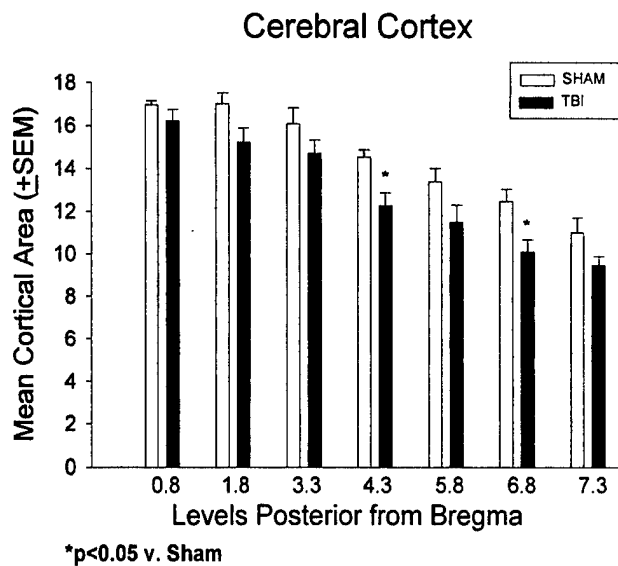

Fig. 3 Cerebral cortical area measurements at several posterior bregma levels. Values from TBI animals were reduced compared to sham animals across all bregma. Two levels (4.3 and 6.8) demonstrated significant area loss compared to sham values

pearance to the tissue (Fig. 2B). Higher magnification of the traumatized hemisphere demonstrated a general thinning of the cortical layer and a marked thinning of the external capsule (Fig. 2C). Furthermore, abnormal Luxol-fast blue staining within the middle fibers of the corpus callosum (Fig. 2D) compared to sham animals was observed (Fig. 2E). This abnormal appearance may indicate a loss of myelin. In addition to dramatic atrophy within the external capsule, there was also white matter tissue loss in the ipsilateral cerebral peduncle of TBI animals (Fig. 2F) compared to sham-operated rats (Fig. 2G) at 1 year.

Area and volume measurements

Repeated measures analysis of ipsilateral cerebral cortical areas (Fig. 3) demonstrated significant differences ($P < 0.05$) between TBI and sham-operated rats. One-way ANOVA analysis for each bregma level revealed two levels posterior from bregma (4.3 and 6.8) that were significantly different ($P < 0.05$) from sham-operated animals. Although overall cortical volume was not significantly different between TBI and sham-operated rats, significant differences in cortical areas were seen at specific bregma levels (Fig. 2A). The areas included somatosensory cortex, parietal, auditory and visual cortices ipsilateral to the injury [40]. Analysis of other gray matter structures (Fig. 4) revealed no significant reductions in overall structural volume.

In contrast to the findings in gray matter structures, TBI volume measurements of the ipsilateral external capsule (Fig. 5A) were significantly ($P < 0.05$) different from sham animals. The TBI group had a mean volume of 4.93 mm³

compared to 7.92 mm³ for sham-operated animals. The cerebral peduncle (Fig. 5B) also exhibited atrophic changes after TBI. Sham animals had a significantly ($P < 0.007$) larger volume for the ipsilateral cerebral peduncle than FP-injured animals. Significant differences were not observed for volume measurements of the internal capsule or corpus callosum. However, as described above, a lack of Luxol-fast blue staining within the corpus callosum of TBI animals was observed compared to sham-operated rats.

As previously observed at 2 months after FP injury [5] there was a significant ($P < 0.03$) increase in the area and volume of the ipsilateral lateral ventricle (Fig. 6). There was an approximately fivefold expansion of the lateral ventricle at 1 year following TBI. In contrast to these findings on ipsilateral structures, there were no significant differences between TBI and sham animals on any contralateral structures analyzed.

Discussion

The present data support previous studies showing significant gray matter atrophy after experimental TBI in the injured cortex with chronic survival periods and extend these structural abnormalities to white matter changes. These findings are important because white matter changes would be expected to result in circuit dysfunction and possibly underlie many of the long-term behavioral abnormalities associated with TBI.

In modeling human TBI, it is important to describe components of the model that are clinically relevant. Until recently, only gray matter atrophy has been observed after chronic experimental TBI. However, white matter atrophy has been reported in head-injured patient populations [2, 3, 22]. In the present study a double staining procedure was utilized to critically demarcate both gray and white matter structures. Although no significant differences were observed within the overall cerebral cortex volume measurements, when analyzing specific bregma area measurements, significant differences were evident. It would be expected that evidence for regionally specific cortical thinning would be diluted by assessing the entire cerebral cortex. In this regard, progressive atrophy within specified ranges of bregma levels posterior from the injury epicenter has been reported by Smith et al. [47]. In addition, although the present study does not report on earlier time points, Smith et al. documented progressive atrophy at various time points up to 1 year. In particular, their values for tissue loss within the cortex increased over time, possibly indicating an actively expanding deterioration of tissue.

Our laboratory has previously described acute axonal pathology at the light and ultrastructural levels using the present TBI model [6, 14]. Others have also reported axonal pathology after experimental TBI and clarified the pathophysiology of the injury process [26, 39, 41, 42, 43]. Following FP injury, there is an acute swelling of axons

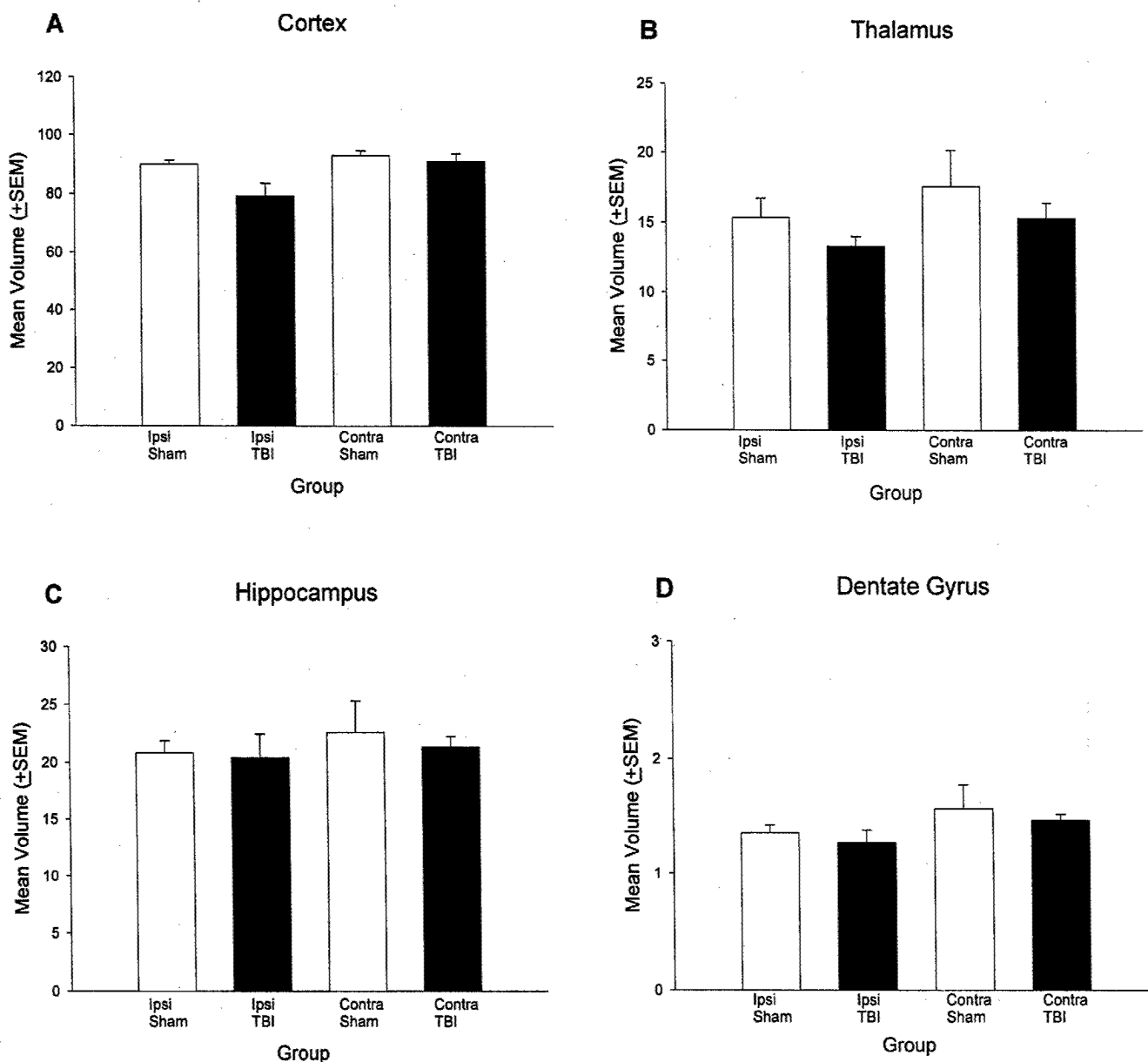

Fig. 4A–D Volume measurements for gray matter structures. **A** Ipsilateral TBI cortical volume measurement is reduced but not significantly different from sham. **B–D** There is also no significant difference between TBI and sham animals in thalamic, hippocampal, or dentate gyrus volumes

and marked intra-axonal ultrastructural changes [14, 41, 43]. Besides morphological changes, we and others have utilized β -amyloid precursor protein (β -APP) as a marker of axonal pathology [6, 42, 48]. An early but transient appearance of β -APP profiles within the ipsilateral striatum after FP injury was demonstrated [6]. In contrast, thalamic accumulation of β -APP within the ventral posterior nucleus was delayed and did not appear until 7 days after trauma. Pierce et al. [42] reported the sustained presence of β -APP from 1 month to 1 year post-injury. In that study, β -APP accumulation was present in the dorsomedial striatum, thalamus, subcortical white matter and cor-

tical regions near the cortical cavity. Based on the present findings, it is unclear whether these white matter changes represent active or passive degenerative processes. Therefore, an important question is whether chronic white matter damage is due to progressive axonal pathology (i.e., Wallerian degeneration) or is a consequence of other white matter disturbances including myelin degeneration.

The incidence of Wallerian degeneration following TBI has been described by many investigators [1, 43, 49]. Povlishock [43] reported that axonal degeneration results from a disconnection within the axon and a rapid degeneration of the distal axonal segment. These axonal changes have been reported to occur rapidly in lower order animals but much more rapidly in higher order animals and humans. However, after human TBI, structural changes within the thalamus can be delayed and not observed until 3 months post-injury [1]. Although loss of cortical neurons (i.e. nutritive centers for the axon) may initially con-

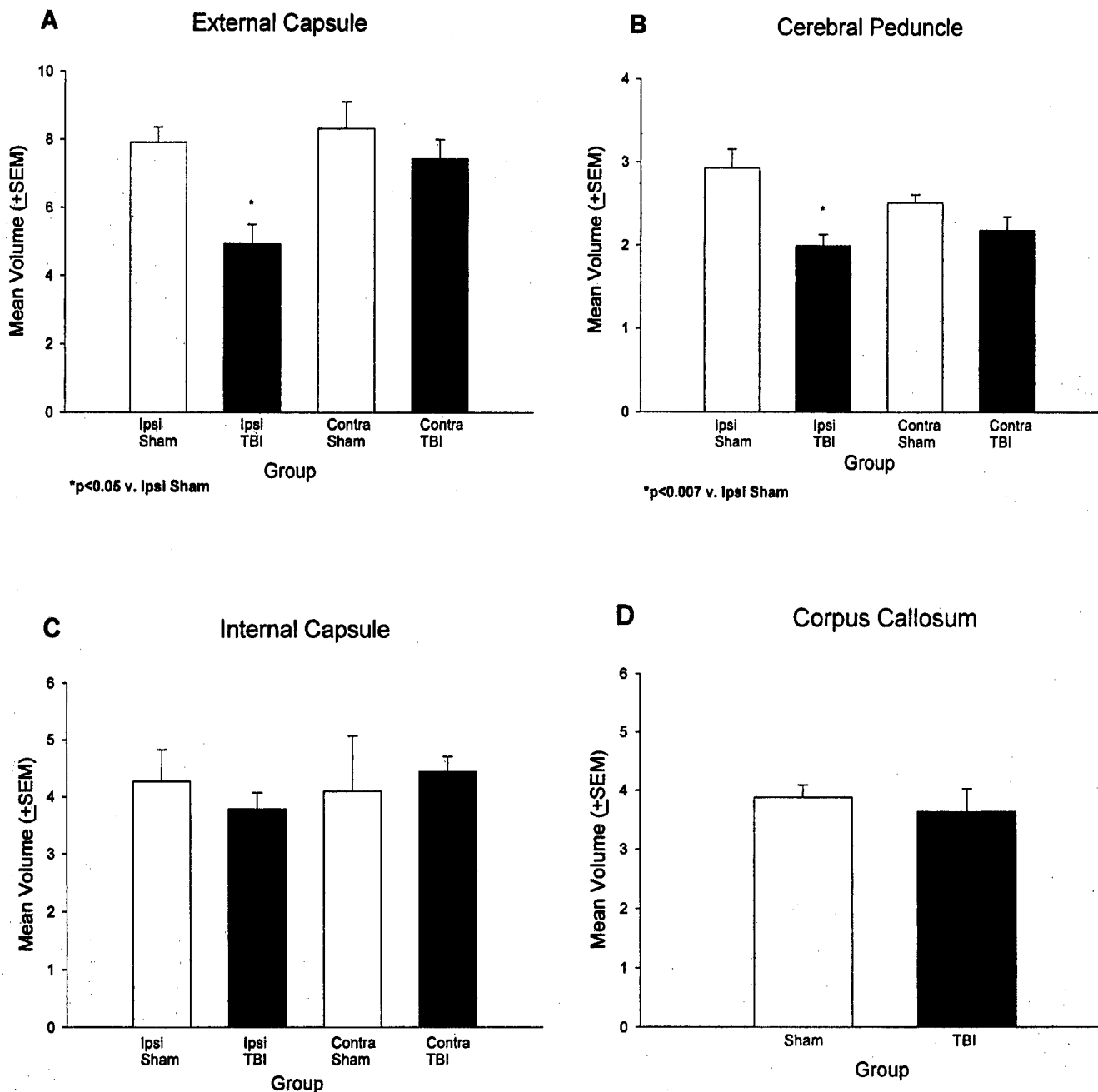

Fig. 5A–D Volume measurements for white matter structures. **A** The external capsule volume is significantly reduced 1 year after trauma compared to sham animals. **B** The ipsilateral cerebral peduncle also showed a significant decrease in volume. **C, D** Both internal capsule and corpus callosum demonstrate no significant decrease in volume following trauma compared to sham animals

tribute to axonal loss it is possible secondary mechanisms of injury may also contribute to the gross atrophy observed in the white matter tracts in the present study. One argument against this suggestion is that the frontal parietal cortical damage produced by this FP model does involve sensory motor areas which have major projections to the external capsule and cerebral peduncle [57]. Therefore, the observed responses in the white matter may be a direct

result of anterograde degeneration rather than some other traumatically induced response capable of causing progressive white matter change. This paper by no means resolves this issue but does question whether Wallerian degeneration is the only mechanism underlying the pathogenesis of white matter damage after chronic TBI.

Although the specific pathological pathways contributing to progressive tissue loss after TBI have not been well clarified, several possible mechanisms have been proposed. These include apoptotic cell death ([8, 9, 10, 11, 21, 28, 37, 58], for review see [44]), inflammation [25, 35, 38] and excitotoxicity in white matter tracts [27, 34, 50]. Another mechanism that may participate in progressive damage is prolonged regional hypoperfusion. In this regard, acute and subacute hemodynamic abnormalities have been

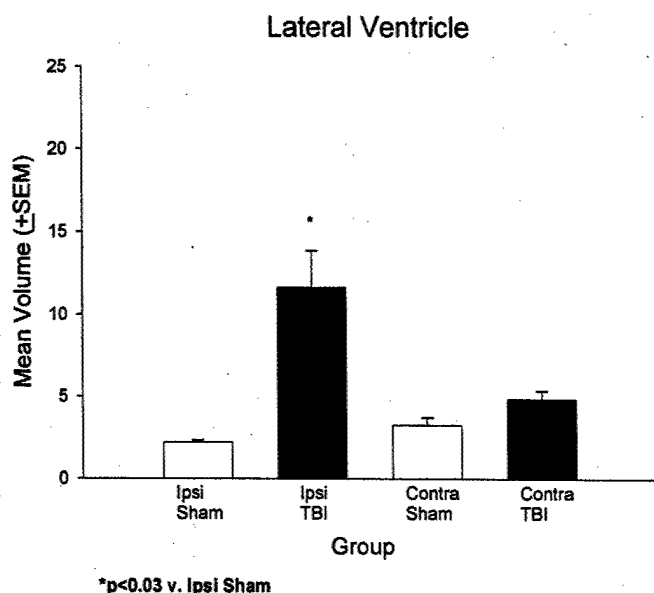

Fig. 6 Volume measurements for the lateral ventricle. There is marked expansion of the ipsilateral lateral ventricle after TBI when compared to sham animals. The increase is greater than that previously reported at 2 months from this laboratory [5], indicating continued atrophic changes at more chronic time points

described by various laboratories after TBI [7, 13, 16, 17, 23, 32, 59, 60]. Importantly, several clinical studies have reported the presence of areas of hypoperfusion chronically after trauma [4, 52]. Terayama and colleagues [52] demonstrated chronic reductions in ICBF within the putamen, thalamus and subcortical white matter more than six years after human TBI. Cognitive recovery after trauma has also been reported to correlate with improvements in white matter blood flow [53]. A recent study by Kurumatani et al. [29] reported changes in neurofilament-H and myelin basic protein in white matter following two months of chronic hypoperfusion. Interestingly, in that study damage to the myelin sheath was reported to precede axonal damage. At this time, it is unknown whether the present TBI model produces chronic hypoperfusion. If this is the case, then appropriate treatment strategies may be tested to improve post-traumatic perfusion and/or inhibit ischemic pathophysiological mechanisms leading to white matter vulnerability.

Whether progressive damage after brain injury is due to long lasting post-traumatic consequences primarily resulting from the initial insult and/or result from active secondary injury mechanisms remains to be determined. In order to provide effective treatment strategies for behavioral abnormalities after experimental TBI, the pathogenesis of acute as well as progressive injury mechanisms must be clarified. The present model of progressive gray and white matter atrophy appears to be an appropriate model in which to clarify these issues.

Acknowledgements The authors wish to thank Susan Kraydieh and George Lotocki for their technical assistance. This study was supported by NS 30291 and US Army DAMD 17-02-1-0190.

References

- Adams JH, Graham DI, Jennett B (2000) The neuropathology of the vegetative state after an acute brain insult. *Brain* 123: 1327–1338
- Anderson CV, Bigler ED (1994) The role of caudate nucleus and corpus callosum atrophy in trauma-induced anterior horn dilation. *Brain Inj* 8:565–569
- Anderson CV, Bigler ED (1995) Ventricular dilation, cortical atrophy, and neuropsychological outcome following traumatic brain injury. *J Neuropsychiatry Clin Neurosci* 7:42–48
- Barclay L, Zemcov A, Reichert W, Blass JP (1985) Cerebral blood flow decrements in chronic head injury syndrome. *Biol Psychiatry* 20:146–157
- Bramlett HM, Dietrich WD, Green EJ, Busto R (1997) Chronic histopathological consequences of fluid-percussion brain injury in rats: effects of post-traumatic hypothermia. *Acta Neuropathol* 93:190–199
- Bramlett HM, Kraydieh S, Green EJ, Dietrich WD (1997) Temporal and regional patterns of axonal damage following traumatic brain injury: a beta-amyloid precursor protein immunocytochemical study in rats. *J Neuropathol Exp Neurol* 56: 1132–1141
- Bryan RM, Cherian L, Robertson C (1995) Regional cerebral blood flow after controlled cortical impact injury in rats. *Anesth Analg* 80:687–695
- Clark RSB, Kochanek PM, Chen M, Watkins SC, Marion DW, Chen J, Hamilton RL, Loeffert JE, Graham SH (1999) Increases in Bcl-2 and cleavage of caspase-1 and caspase-3 in human brain after head injury. *FASEB J* 13:813–821
- Clark RSB, Kochanek PM, Watkins SC, Chen M, Dixon CE, Seidberg NA, Loeffert JE, Nathaniel PD, Jin KL, Graham SH (2000) Caspase-3 mediated neuronal death after traumatic brain injury in rats. *J Neurochem* 74:740–753
- Conti AC, Raghupathi R, Trojanowski JQ, McIntosh TK (1998) Experimental brain injury induces regionally distinct apoptosis during the acute and delayed post-traumatic period. *J Neurosci* 18:5663–5672
- Crowe MJ, Bresnahan JC, Shuman SL, Masters JN, Beattie MS (1997) Apoptosis and delayed degeneration after spinal cord injury in rats and monkeys. *Nat Med* 3:73–77
- Cullum CM, Bigler ED (1986) Ventricle size, cortical atrophy and the relationship with neuropsychological status in closed head injury: a quantitative analysis. *J Clin Exp Neuropsychol* 8:437–452
- Dewitt DS, Jenkins LW, Wei EP, Lutz H, Becker DP, Kontos HA (1986) Effects of fluid-percussion brain injury on regional cerebral blood flow and pial arteriolar diameter. *J Neurosurg* 64:787–794
- Dietrich WD, Alonso O, Halley M (1994) Early microvascular and neuronal consequences of traumatic brain injury: a light and electron microscopic study in rats. *J Neurotrauma* 11:289–301
- Dietrich WD, Alonso O, Busto R, Globus MY-T, Ginsberg MD (1994) Post-traumatic brain hypothermia reduces histopathological damage following concussive brain injury in the rat. *Acta Neuropathol* 87:250–258
- Dietrich WD, Alonso O, Busto R, Prado R, Dewanjee S, Dewanjee MK, Ginsberg MD (1996) Widespread hemodynamic depression and focal platelet accumulation after fluid percussion brain injury: a double-label autoradiographic study in rats. *J Cereb Blood Flow Metab* 16:481–489
- Dietrich WD, Alonso O, Busto R, Prado R, Zhao W, Dewanjee MK, Ginsberg MD (1998) Posttraumatic cerebral ischemia after fluid percussion brain injury: an autoradiographic and histopathological study in rats. *Neurosurg* 43:585–594
- Dikmen S, Temkin N, McLean A, Wyler A, MacHamer J (1987) Memory and head injury severity. *J Neurol Neurosurg Psychiatry* 50:1613–1618
- Dixon CE, Lyeth BG, Povlishock JT, et al (1987) A fluid percussion model of experimental brain injury in the rat. *J Neurosurg* 67:110–119

20. Dixon CE, Kochanek PM, Yan HQ, Schiding JK, Griffith RG, Baum E, Marion DW, DeKosky ST (1999) One-year study of spatial memory performance, brain morphology, and cholinergic markers after moderate controlled cortical impact in rats. *J Neurotrauma* 16:109–122
21. Eldadah BA, Faden AI (2000) Caspase pathways, neuronal apoptosis, and CNS injury. *J Neurotrauma* 17:811–829
22. Gale SD, Burr RB, Bigler ED, Blatter D (1993) Fornix degeneration and memory in traumatic brain injury. *Brain Res Bull* 32:345–349
23. Ginsberg MD, Zhao W, Alonso OF, Loores-Estades JY, Dietrich WD, Busto R (1997) Uncoupling of local cerebral glucose metabolism and blood flow following acute fluid-percussion injury in rats. *Am J Physiol* 272:H2859–H2868
24. Graham DI, Adams JH, Nicoll JAR, Maxwell WL, Gennarelli TA (1995) The nature, distribution and causes of traumatic brain injury. *Brain Pathol* 5:397–406
25. Graham DI, McIntosh TK, Maxwell WL, Nicoll JAR (2000) Recent advances in neurotrauma. *J Neuropathol Exp Neurol* 59:641–651
26. Graham DI, Raghupathi R, Saatman KE, Meaney D, McIntosh TK (2000) Tissue tears in the white matter after lateral fluid percussion brain injury in the rat: relevance to human brain injury. *Acta Neuropathol* 99:117–124
27. Grossman SD, Wolfe BB, Yasuda RP, Wrathall JR (1999) Alterations of AMPA receptor subunit expression after experimental spinal cord contusion injury. *J Neurosci* 19:5711–5720
28. Keane RW, Kraydieh S, Lotocki G, Alonso OF, Aldana P, Dietrich WD (2001) Apoptotic and antiapoptotic mechanisms after traumatic brain injury. *J Cereb Blood Flow Metab* 21:1189–1198
29. Kurumatani T, Kudo T, Ikura Y, Takeda M (1998) White matter changes in the gerbil under chronic cerebral hypoperfusion. *Stroke* 29:1058–1062
30. Levin HS, Grossman RG, Rose JE, Teasdale G (1979) Long-term neuropsychological outcome of closed head injury. *J Neurosurg* 10:412–422
31. Levin HS, Amparo E, Eisenberg HM, Williams DH, High WM Jr, McArdle CB, Weiner RL (1987) Magnetic resonance imaging and computerized tomography in relation to the neurobehavioral sequelae of mild and moderate head injuries. *J Neurosurg* 66:706–713
32. Lewelt W, Jenkins LW, Miller JD (1980) Autoregulation of cerebral blood flow after experimental fluid percussion injury of the brain. *J Neurosurg* 53:500–511
33. Mayeux R, Ottman R, Rang MX, et al (1993) Genetic susceptibility and head injury as risk factors for Alzheimer's disease among community-dwelling elderly persons and their first-degree relatives. *Ann Neurol* 33:494–501
34. McDonald JW, Althomsons SP, Hyre KL, Choi DW, Goldberg MP (1998) Oligodendrocytes from forebrain are highly vulnerable to AMPA/kainate receptor-mediated excitotoxicity. *Nat Med* 4:291–297
35. McIntosh TK, Saatman KE, Raghupathi R, Graham DI, Smith DH, Lee VM, Trojanowski JQ (1998) The Dorothy Russell Memorial Lecture. The molecular and cellular sequelae of experimental traumatic brain injury: pathogenetic mechanisms. *Neuropathol Appl Neurobiol* 24:251–267
36. Mortimer JA, Duijn CM van, Chandra V (1991) Head trauma as a risk factor for Alzheimer's disease: a collaborative reanalysis of case-controlled studies. *Int J Epidemiol* 20 (Suppl 2): S28–S35
37. Newcomb JK, Zhao X, Pike BR, Hayes RL (1999) Temporal profile of apoptotic-like changes in neurons and astrocytes following controlled cortical impact injury in the rat. *Exp Neurol* 158:76–88
38. Nonaka M, Chen X-H, Pierce JES, Leoni MJ, McIntosh TK, Wolf JA, Smith DH (1999) Prolonged activation of NF- κ B following traumatic brain injury in rats. *J Neurotrauma* 16:1023–1034
39. Okonkwo DO, Pettus EH, Moroi J, Povlishock JT (1998) Alteration of the neurofilament sidearm and its relation to neurofilament compaction occurring with traumatic axonal injury. *Brain Res* 784:1–6
40. Paxinos G, Watson C (1982) The rat brain in stereotaxic coordinates. Academic Press, New York
41. Pettus EH, Povlishock JT (1996) Characterization of a distinct set of intra-axonal ultrastructural changes associated with traumatically induced alteration in axolemmal permeability. *Brain Res* 722:1–11
42. Pierce JES, Smith DH, Trojanowski JQ, McIntosh TK (1998) Enduring cognitive, neurobehavioral and histopathological changes persist for up to one year following severe experimental brain injury in rats. *Neuroscience* 87:359–369
43. Povlishock JT (1992) Traumatically induced axonal injury: pathogenesis and pathobiological implications. *Brain Pathol* 2: 1–12
44. Raghupathi R, Graham DI, McIntosh TK (2000) Apoptosis after traumatic brain injury. *J Neurotrauma* 17:927–938
45. Reider-Groswasser I, Cohen M, Costeff H, Groswasser Z (1992) Late CT findings in brain trauma: relationship to cognitive and behavioral sequelae and to vocational outcome. *Am J Roentgenol* 160:147–152
46. Sbordone RJ, Litter JC, Pettler-Jennings P (1995) Recovery of function following severe traumatic brain injury: a retrospective 10-year follow-up. *Brain Inj* 9:285–299
47. Smith DH, Chen X-H, Pierce JES, Wolf JA, Trojanowski JQ, Graham DI, McIntosh TK (1997) Progressive atrophy and neuron death for one year following brain trauma in the rat. *J Neurotrauma* 14:715–727
48. Stone JR, Singleton RH, Povlishock JT (2000) Antibodies to the C-terminus of the beta-amyloid precursor protein (APP): a site specific marker for the detection of traumatic axonal injury. *Brain Res* 871:288–302
49. Strich SJ (1956) Diffuse degeneration of the cerebral white matter in severe dementia following head injury. *J Neurol Neurosurg Psychiatry* 19:163–185
50. Stys PK, Li S (2000) Glutamate-induced white matter injury: excitotoxicity without synapses. *Neuroscientist* 6:230–233
51. Sutton RL, Lescaudron L, Stein DG (1993) Unilateral cortical contusion injury in the rat: vascular disruption and temporal development of cortical necrosis. *J Neurotrauma* 10:135–149
52. Terayama Y, Meyer JS, Kawamura J, Weathers S (1991) Role of thalamus and white matter in cognitive outcome after head injury. *J Cereb Blood Flow Metab* 11:852–860
53. Terayama Y, Meyer JS, Kawamura J, Weathers S (1993) Cognitive recovery correlates with white-matter restitution after head injury. *Surg Neurol* 39:177–186
54. Timming R, Orrison W, Mikula JA (1982) Computerized tomography and rehabilitation outcome after severe head trauma. *Arch Phys Med Rehabil* 63:154–159
55. Uzzell BP, Dolinskas CA, Wiser RF, Langfitt TW (1987) Influence of lesions detected by computed tomography on outcome and neuropsychological recovery after severe head injury. *Neurosurgery* 20:396–402
56. Van der Naalt J, Hew JM, Zomer AH van, Sluiter WJ, Minderhoud JM (1999) Computed tomography and magnetic resonance imaging in mild to moderate head injury: early and late imaging related to outcome. *Ann Neurol* 46:70–78
57. Wise SP, Jones EG (1977) Cells of origin and terminal distribution of descending projections of the rat somatic sensory cortex. *J Comp Neurol* 175:129–158
58. Yakovlev AG, Knoblach SM, Fan L, Fox GB, Goodnight R, Faden AI (1997) Activation of CPP32-like caspases contributes to neuronal apoptosis and neurological dysfunction after traumatic brain injury. *J Neurosci* 17:7415–7424
59. Yamakami I, McIntosh TK (1989) Effects of traumatic brain injury on regional cerebral blood flow in rats as measured with radiolabeled microspheres. *J Cereb Blood Flow Metab* 9:117–124
60. Yuan X-Q, Prough DS, Smith TL, Dewitt DS (1988) The effects of traumatic brain injury on regional cerebral blood flow in rats. *J Neurotrauma* 5:289–301
61. Zilles L (1985) The cortex of the rat. A stereotaxic atlas. Springer, New York Berlin Heidelberg